

Use of adjuvant hyperbaric oxygen therapy in a patient with traumatic inoculation of mucormycosis resulting in extremity amputation

Michelle Kruse, Stanton Nielsen, Arthur Berg  , Sanjeev Kaul

Hackensack University Medical Center, Hackensack, New Jersey, USA

Correspondence to

Dr Arthur Berg, Hackensack University Medical Center, Hackensack, NJ 07601, USA; aberg134@gmail.com

CASE PRESENTATION

A 64-year-old man with uncontrolled diabetes mellitus presented to the emergency department with worsening left lower extremity pain, hypotension, fever and altered mental status (figure 1). Eleven days prior, he was involved in a motorcycle collision wherein he underwent internal fixation of his distal left fibula and pinning of his left metatarsals. Given his overlying cellulitis and septic shock, our surgical team was consulted immediately for the presumptive diagnosis of necrotizing fasciitis. He was started on broad spectrum antibiotics and taken for emergent surgical debridement. The underlying suspicion was that the infection had spread to his knee joint, so the proximal extent of his subcutaneous debridement extended to his femur. His cultures grew *Enterococcus faecalis*; however, despite culture-directed antibiotic therapy and multiple subsequent debridements, his infectious course persisted, and he even required an above knee amputation. Below is a photograph of his wound.

What would you do next?

- A. More aggressive debridement and hip disarticulation if needed.

- B. Topical rifampin powder and antibiotic beads.
C. Broadened antibiotic coverage with no further surgical debridements.
D. Histopathology for fungal etiologies with empiric antifungal therapy.

What we did and why:

Multiple cultures were obtained from the soft tissue infection and specimens sent for pathology. These showed infiltration of fungal organisms with ribbon-like hyphae morphologically consistent with mucormycosis. The patient was started on amphotericin B and underwent several hyperbaric oxygen (HBO) treatments. Within 72 hours, he was able to have successful closure of the amputation stump. He did not require further debridements and was discharged to a rehabilitation facility.

DISCUSSION

Mucormycosis is a rare aggressive fungal infection from the order of Mucorales caused by Zygomycetes.^{1,2} It can result in five different manifestations including cutaneous, pulmonary, disseminated, rhino-orbito-cerebral and gastrointestinal involvement.^{3,4} This fungal infection typically affects those with immunocompromising states such as diabetes mellitus, corticosteroid use, hematological malignancy, solid organ or blood stem cell transplantation.^{4,5} Transmission can occur from inoculation, inhalation or ingestion of spores from the environment.⁴ Diagnosis is based on tissue biopsy and culture on Sabouraud dextrose agar resulting in fluffy white, gray or brownish color. Microscopically examined on periodic acid-Schiff or Gomori methenamine silver nitrate staining, mucormycosis will show as broad, aseptate hyphae with right angle branching.^{4,5}

Mucormycosis has a strong ability to invade blood vessels leading to endothelial damage resulting in thrombosis, infarction and tissue destruction.⁶ This can manifest as necrotizing cellulitis around the wound that is unresponsive to antibiotics resulting in a rapidly progressive and extensive tissue necrosis from delay in diagnosis. Medical therapy for mucormycosis has been shown successful with lipid formulas of amphotericin B at 5 mg/kg/day. New therapies such as isavuconazole have also been approved for treatment if amphotericin B is not feasible. Posaconazole has been looked at as a salvage therapy or unresponsive to amphotericin B.⁶ Survival of mucormycosis infections if not treated has shown to be 3%, for those treated with amphotericin B was 61%, for surgery alone was



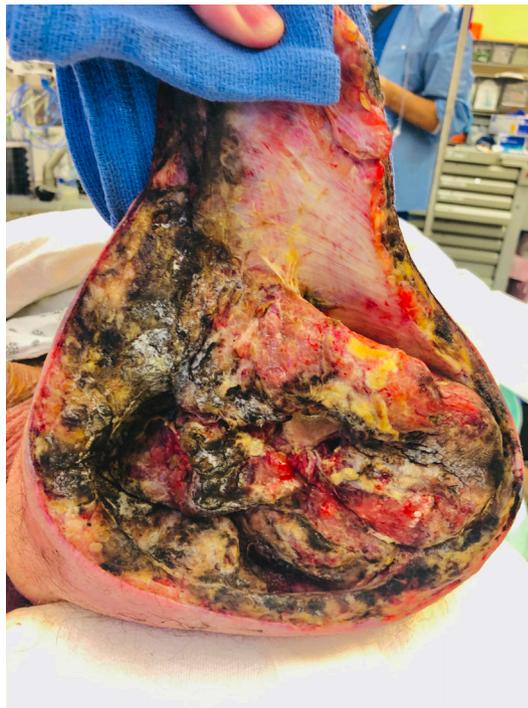

Figure 1 Lower extremity amputation stump site.

© Author(s) (or their employer(s)) 2020. Re-use permitted under CC BY-NC. No commercial re-use. See rights and permissions. Published by BMJ.

To cite: Kruse M, Nielsen S, Berg A, et al. *Trauma Surg Acute Care Open* 2020;**5**:e000434.

57% and those with combination of surgery and amphotericin B was 70%.⁷ Since mucormycosis is highly angioinvasive, HBO therapy is being used as an adjunctive therapy in stable patients to improve vascularity and angiogenesis therefore oxygen delivery.^{6,8} In a review of 28 cases, HBO was shown to be beneficial in patients with diabetes mellitus with a survival of 94% but not in patients with malignancies or transplants.⁶ However, since this infection is rare, a randomized control trial has not been conducted to assess the impact of this adjuvant therapy.⁸

Often if patients survive mucormycosis, this leads to disfigurement due to surgical debridement as did in our case. This patient underwent multiple surgical take backs for debridements including above the knee amputation due to suspicion of necrotizing fasciitis from the highly progressive nature of disease. However, the patient was unresponsive to broad spectrum antibiotics and surgical intervention. Due to mechanism, immunocompromised state, unresponsive to debridement and broad spectrum antibiotics, a high suspicion for alternative diagnosis was considered. A tissue culture also resulted in Mucor species, and his treatment became much more effective. Despite delay in diagnosis and initiation of amphotericin B, the combination therapy of medical and surgical treatment resulted in survival, and hip disarticulation was avoided.

Contributors All of the authors including myself, AB, have made substantial contributions to the design of the case report, drafting it and have had final approval of the article before being submitted.

Funding The authors have not declared a specific grant for this research from any funding agency in the public, commercial or not-for-profit sectors.

Competing interests None declared.

Patient consent for publication Not required.

Provenance and peer review Not commissioned; externally peer reviewed.

Open access This is an open access article distributed in accordance with the Creative Commons Attribution Non Commercial (CC BY-NC 4.0) license, which permits others to distribute, remix, adapt, build upon this work non-commercially, and license their derivative works on different terms, provided the original work is properly cited, appropriate credit is given, any changes made indicated, and the use is non-commercial. See: <http://creativecommons.org/licenses/by-nc/4.0/>.

ORCID iD

Arthur Berg <http://orcid.org/0000-0002-3585-8707>

REFERENCES

- 1 Prabhu RM, Patel R. Mucormycosis and entomophthoromycosis: a review of the clinical manifestations, diagnosis and treatment. *Clin Microbiol Infect* 2004;10:31–47.
- 2 Arnáiz-García ME, Alonso-Peña D, González-Vela MdelC, García-Palomo JD, Sanz-Giménez-Rico JR, Arnáiz-García AM. Cutaneous mucormycosis: report of five cases and review of the literature. *J Plast Reconstr Aesthet Surg* 2009;62:e434–41.
- 3 Skiada A, Pagano L, Groll A, Zimmerli S, Dupont B, Lagrou K, Lass-Flörl C, Bouza E, Klimko N, Gaustad P, et al. Zygomycosis in Europe: analysis of 230 cases accrued by the registry of the European Confederation of medical mycology (ECMM) Working group on zygomycosis between 2005 and 2007. *Clin Microbiol Infect* 2011;17:1859–67.
- 4 Stasiak M, Samet A. Mucormycosis complicating lower limb crash injury in a multiple traumatised patient: an unusual case. *Case Reports* 2009;2009:bcr10.2008.1170.
- 5 Castrejón-Pérez AD, Welsh EC, Miranda I, Ocampo-Candiani J, Welsh O. Cutaneous mucormycosis. *An Bras Dermatol* 2017;92:304–11.
- 6 Sipsas NV, Gamaletsou MN, Anastasopoulou A, Kontoyiannis DP. Therapy of mucormycosis. *J Fungi* 2018;4:90.
- 7 Roden MM, Zaoutis TE, Buchanan WL, Knudsen TA, Sarkisova TA, Schaufele RL, Sein M, Sein T, Chiou CC, Chu JH, et al. Epidemiology and outcome of zygomycosis: a review of 929 reported cases. *Clin Infect Dis* 2005;41:634–53.
- 8 Quandahl R, Cooper JS. Hyperbaric, Zygomycotic Infections. *StatPearls*. Treasure Island (FL): StatPearls Publishing, 2019.